

Clare Rusbridge BVMS PhD DipECVN MRCVS
European and RCVS and European Specialist In Veterinary Neurology
Stone Lion Veterinary Hospital
41 High Street,
Wimbledon,
London, SW19 5AU

Tel: +44 (0)208 946 4228

Date: 25/07/2011 To whom it may concern:

This is to confirm that on the above date the magnetic resonance images (MRI) of **Homerbrent Equerry** (Quilly) **– AF03918301** obtained on **6**th **July 2011** were reviewed

Blenheim CKCS, male, DOB 21st May 2005, microchip 985140000158245

Owner - D A Schuller-Kuyper

These images reveal:

Chiari like malformation of the caudal skull YES - mild

Dilatation of the central canal YES

central canal dilatation and surrounding spinal cord oedema in C3 region

Syringomyelia

Ventricular dilatation MILD

Mucoid material in **BOTH** tympanic bullae (right more than left)

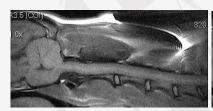

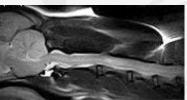

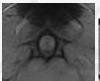



This dog was **6.1 years old** at the time of scanning. Using the informal CKCS classification scheme the grade of **A** would be attributed to this individual. This dog is mildly affected and is over 6 years of age and this should be taken into account when making breeding decisions.

Clare Rusbridge BVMS PhD DipECVN MRCVS RCVS and European Specialist In Veterinary Neurology

For information on all aspects of syringomyelia visit http://www.veterinary-neurologist.co.uk